



Paul



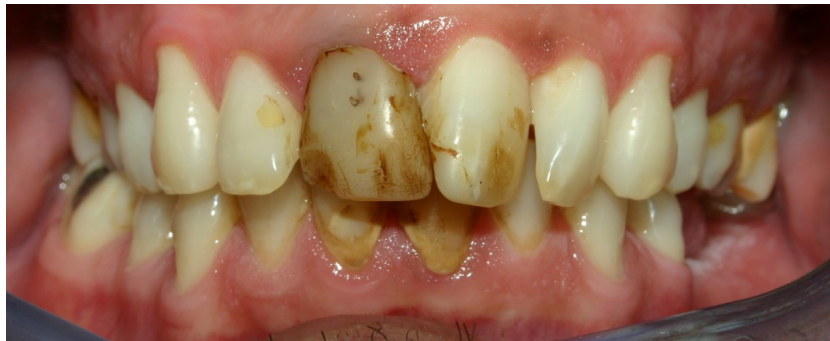

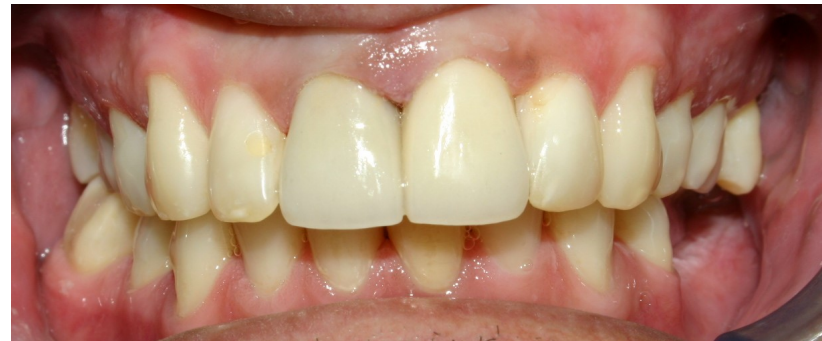

Paul had a very discoloured front tooth. The nerve had previously been removed and a root canal performed. By placing a ceramic crown on the front tooth and the adjoining tooth beside it, we have been able to achieve a fantastic cosmetic result.