



Lyn



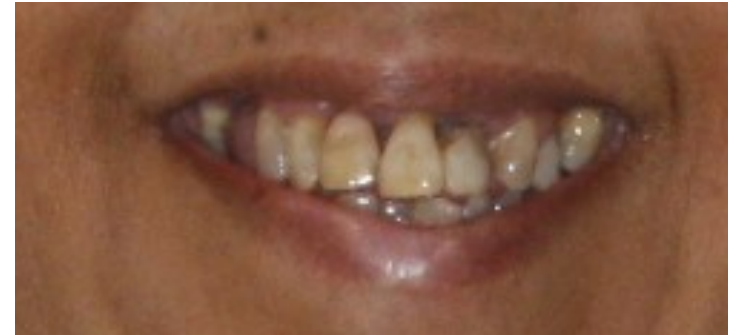

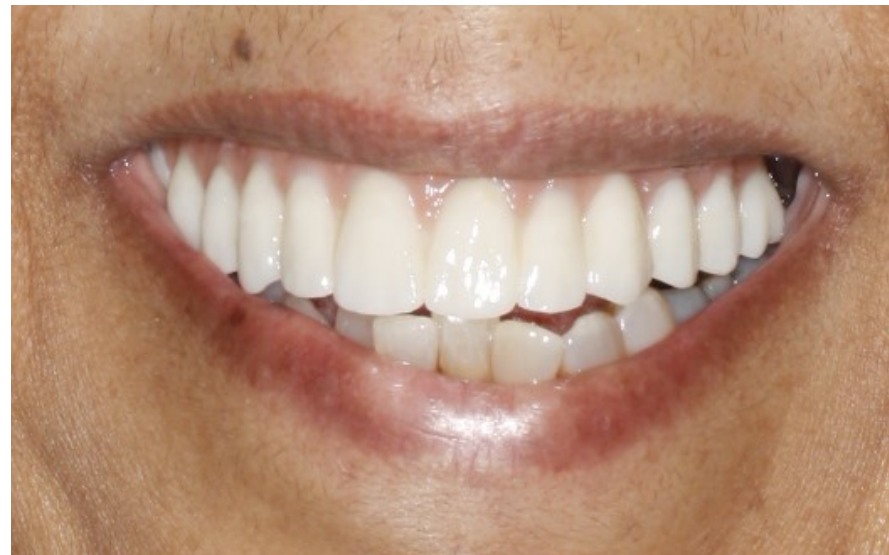

Lyn had advanced periodontal disease and bone loss. Her upper teeth had a poor prognosis and were extracted and replaced with an all on X fixed ceramic prosthesis. Her lower teeth had periodontal treatment and whitening with a great result.