



Callum



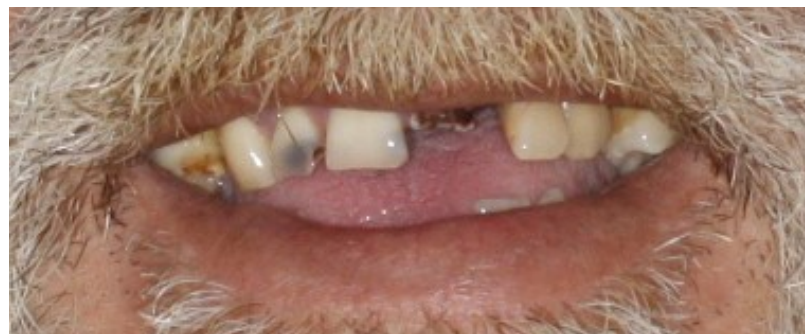

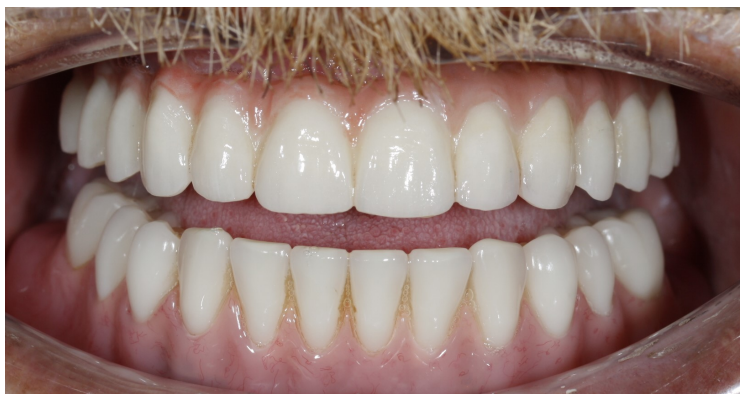

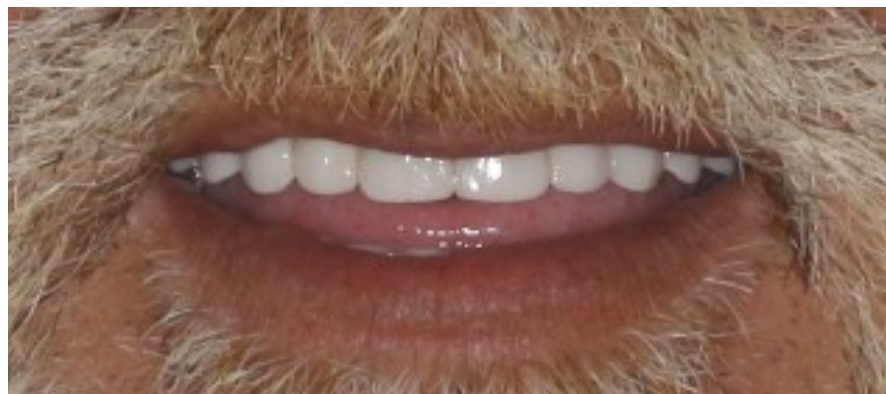

Callum had decayed, broken and missing teeth. We used a combination of upper implants with a fixed ceramic prosthesis and two lower implants with an acrylic clip on denture. This is a good example of how a combined fixed and removable option can be used to achieve a great result.